

Cherry Angioma Removal In Naples, FL The abrupt development of numerous and substantial cherry angiomas is called eruptive cherry angiomas. It is simple to puzzle cherry angiomas with spider angiomas, which likewise have a trademark red mole. The distinction between the two is the distinct, reddish extensions that expanded from the red area of the spider [Cryosonic](#) angioma. Their intense red color takes place due to the dilated veins.

Nevertheless, if you notice an unexpected outbreak of several sores, visit a medical professional, as they can be an additional sort of angioma. If the appearance is difficult, looking for specialist treatment is an option.

However, there is no actual need to obtain them eliminated unless they are bleeding or excruciating. However, one exemption is when a purpuric halo surrounds an angioma. This light red or purple shade surrounding the angioma could suggest key systemic amyloidosis, according to a research study published in 2018. Amyloidosis is an unusual however significant condition that results when the healthy protein amyloid develops in organs and causes their functioning to reduce. If you discover a halo around an angioma, talk to your physician.

Just how expensive is it to get rid of a cherry angioma?

Price of elimination can vary from \$200 to \$400 for a session. A collection of them can usually be dealt with in one session. Cherry angiomas can be eliminated utilizing a few common techniques. It normally just takes one therapy to eliminate them.

What Creates Cherry Angiomas?

- Cherry angiomas, or red moles, are little, intense red skin growths brought on by clusters of blood vessels.
- In our Lake Charles dermatology workplace, people receive specialist care in a cozy and pleasant atmosphere.
- Constantly seek the guidance of your physician or various other certified wellness service provider with any kind of questions you may have regarding a medical problem.
- You might have attempted to think of when you damaged on your own, however then, days or even weeks later on, the red dot is still there, so injury seems an unlikely reason.
- Did your doctor tell you that they are safe and individuals obtain them as they age?

Typically round or oval, they show up anywhere on the body and are most typical in grownups over 30, though they can also take place in more youthful people. Seek medical attention if angiomas hemorrhage or have any unusual modifications in look. As a result of the feasible link to liver condition, you must notify your doctor if you create cherry angiomas. A skin doctor can usually detect people with a quick and pain-free assessment. Cherry Angioma is a heavyweight for a little, benign red development on the skin that is made up of small blood vessels (which supplies its particular red shade).

Clinical Conditions

One study kept in mind that over 75 percent of individuals over 75 years old have them. Cherry angiomas are typically safe, yet if you notice adjustments in a mole or skin development, maybe a sign of skin cancer cells. A skin doctor or physician can check these growths to see to it they're not something extra significant. Some choices might require multiple treatments to achieve the desired outcomes. The all-natural aging procedure causes the development of cherry angiomas in most healthy adults. Cherry angiomas are intense red or burgundy bumps composed of little capillary. The moles exist as little circular forms with smooth surface areas which usually gauge 1-3 millimeters in size. While these growths are normally harmless, they can be an aesthetic concern for some people. Cherry angiomas most frequently show up on the upper body, arms, and shoulders, yet they can develop anywhere on the body.

Exactly How Can I Set Apart Cherry Angiomas From Other Skin Developments?

Our acclaimed dermatologists offer thoughtful, expert care for all your skin wellness needs. We are happy to provide the most advanced general, surgical, and cosmetic dermatologic solutions in the Knoxville region. Eliminating them is a personal choice, and many individuals do so for aesthetic factors. This means they'll eliminate a tiny item of the area or the whole growth and analyze it to verify whether it's harmless or if there's another condition. In uncommon cases, they might be spider angiomas, which can suggest a hidden issue, such as liver damage.



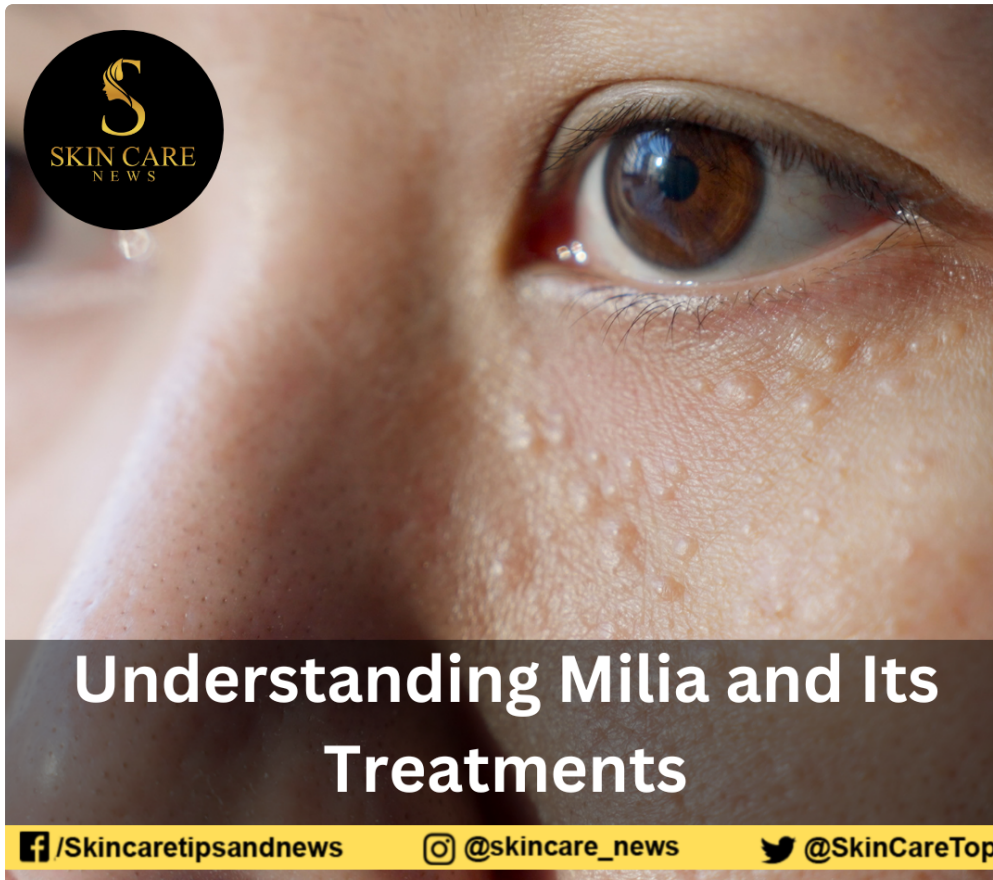

HOW TO DESCRIBE DERMATOLOGIC LESIONS



Assessment/
documentation
of skin lesions should
include:

- Lesion type
- Lesion configuration
- Location
- Distribution
- Color
- Measurements, when appropriate

Configuration of Lesions



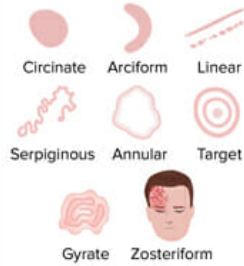

Distribution of Lesions



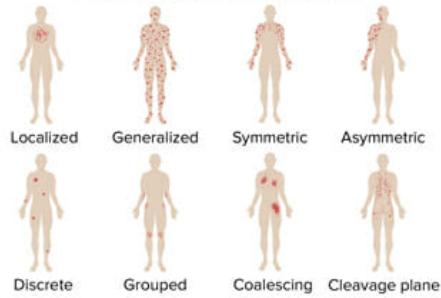

Types of Dermatologic Lesions

Name	Macule	Papule	Plaque	Nodule	Tumor
Appearance					
Description	Localized changes in skin color < 1 cm in diameter	Solid, elevated lesion < 0.5 cm in diameter	Solid, elevated lesion > 0.5 cm in diameter	Solid, elevated, extends into dermis or subcutaneous tissue; 0.5–2 cm in diameter	Same as nodule, only > 2 cm in diameter